## Initial Assessment of Shock Etiology in a Critically III Patient



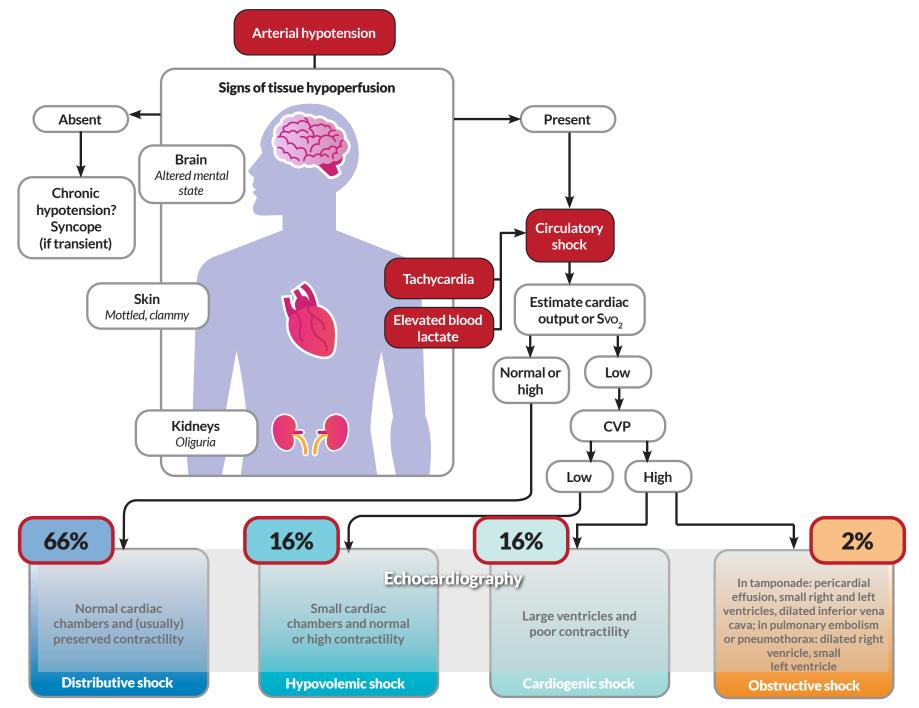

COVID Activated Emergency Scaling of Anesthesiology Responsibilities (CAESAR) ICU | Content developed and sourced in collaboration with ASA, SOCCA, SCCM and APSF Dated: 03/26/2020